

## Calcinosis Universalis – A Rare Case of Radial Nerve Entrapment

Bruno Silva Lopes<sup>1,2\*</sup>, Vera Ermida<sup>1</sup> and Jorge Caldas<sup>1</sup>

<sup>1</sup>Physical Medicine and Rehabilitation Department, Centro Hospitalar Tondela-Viseu, Portugal

<sup>2</sup>Faculdade de Medicina Dentária, Universidade Católica Portuguesa, Viseu, Portugal

### \*Corresponding author:

Bruno Silva Lopes,  
Serviço de Medicina Física e de Reabilitação,  
Centro Hospitalar Tondela-Viseu, Av. Rei  
Dom Duarte, 3504-509 Viseu,  
E-mail: brsilvalopes@gmail.com

Received: 21 Jan 2022

Accepted: 31 Jan 2022

Published: 04 Feb 2022

J Short Name: JCMi

### Copyright:

©2022 Bruno Silva Lopes, This is an open access article distributed under the terms of the Creative Commons Attribution License, which permits unrestricted use, distribution, and build upon your work non-commercially.

### Citation:

Bruno Silva Lopes, Calcinosis Universalis – A Rare Case of Radial Nerve Entrapment. J Clin Med Img. 2022; V6(2): 1-2

### 1. Clinical Image

A 78-year-old female, with a past history of dermatomyositis, presented with a 2-month progressive loss of strength in the extension of her right wrist and fingers associated with hyposthesia on the posterior compartment of the forearm and right hand. On examination, multiple petrous subcutaneous nodules were palpable on her right upper limb – mostly on posterior compartment of her arm and forearm (figure 1). The palpation was not painful and no inflammatory signs were detected. An electroneuromyography was performed, which documented a subacute, sensorimotor right radial neuropathy, moderate in severity, located in the distal half of the right arm. X-ray documented an extensive and diffuse soft

tissue calcification on her right forearm (figure 2), abdomen and lower limbs (figure 3).

Calcinosis cutis is a rare connective tissue disorder characterized by an abnormal deposition of insoluble calcium in the skin, subcutaneous tissues, muscles and tendons. It can occur in isolation but is frequently associated with many autoimmune conditions, namely dermatomyositis or systemic sclerosis, and is commonly associated with functional disability. Even when there is diffuse involvement of subcutaneous and fibrous structures (calcinosis universalis), peripheral nerve entrapment caused by these calcified nodules is extremely rare.



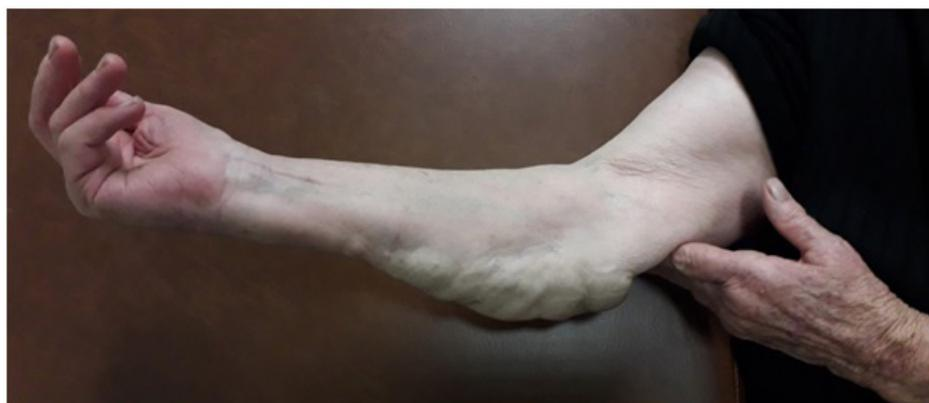

**Figure 1:** Subcutaneous petrous nodules in the right forearm of the patient



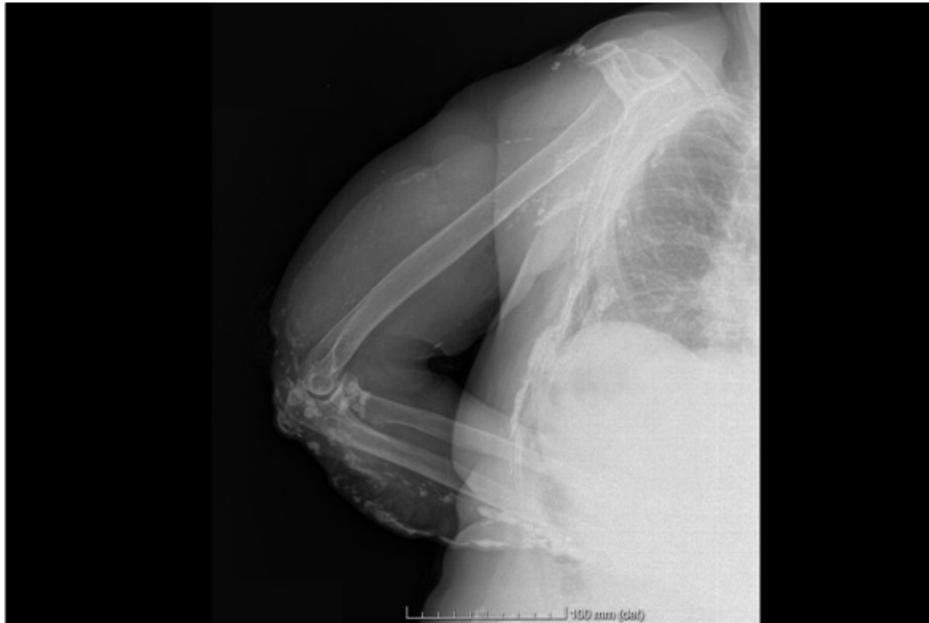

**Figure 2:** Plain film radiograph of her right forearm



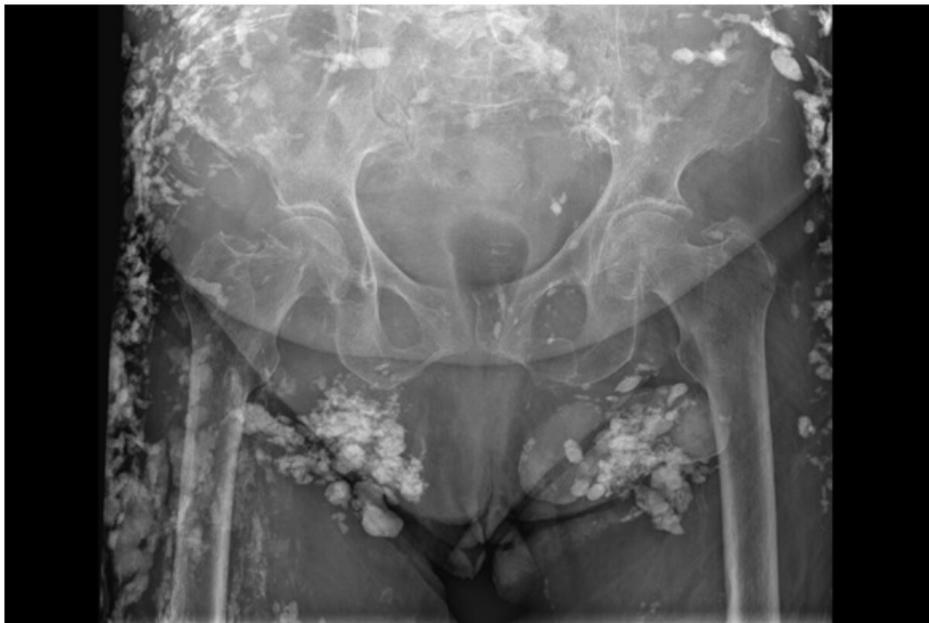

**Figure 3:** Plain film radiograph of the pelvis demonstrated diffuse soft tissue calcification